

U. Janssens

Fortbildung Innere Medizin

The NEW ENGLAND JOURNAL of MEDICINE

REVIEW ARTICLE

Darren B. Taichman, M.D., Ph.D., *Editor*

Cryptogenic Organizing Pneumonia

Talmadge E. King, Jr., M.D., and Joyce S. Lee, M.D.

Introduction

- Organizing pneumonia is a pattern of lung-tissue repair after injury
- It can be cryptogenic or a response to a specific lung injury and is also observed histopathologically in many diverse clinical contexts
- Cryptogenic organizing pneumonia (COP) has no identifiable cause and is classified as a form of idiopathic interstitial pneumonia
- Formerly called bronchiolitis obliterans organizing pneumonia, this form is of clinical interest because it is often misdiagnosed, and when managed appropriately, it is associated with a high recovery rate

Introduction

- Secondary forms of organizing pneumonia are attributable to a specific cause (e.g., viral infection, drug toxicity, inhalation injury, radiation therapy, or cancer) or occur in association with a defined clinical context (e.g., connective-tissue disorder, aspiration, transplantation sequelae, or another interstitial pneumonia)

Table 1. Causes of Secondary Organizing Pneumonia.*

Infection

Bacteria: *Burkholderia cepacia*, *Chlamydia pneumoniae*, *Coxiella burnetii*,
Legionella pneumophila, *Mycoplasma pneumoniae*, *Nocardia asteroides*,
Pseudomonas aeruginosa, *Serratia marcescens*, *Staphylococcus aureus*,
Streptococcus pneumoniae

Viruses: adenovirus, SARS-CoV-2, cytomegalovirus, herpesvirus, HIV,
influenza virus, parainfluenza virus, HHV-7, RSV

Parasites: *Plasmodium vivax*, *Dirofilaria immitis*

Fungi: aspergillus, *Cryptococcus neoformans*, *Penicillium janthinellum*,
Pneumocystis jirovecii

Drugs: amiodarone, nitrofurantoin, bleomycin, methotrexate, freebase
cocaine

Connective-tissue disease: rheumatoid arthritis, Sjögren's syndrome,
polymyositis or dermatomyositis, systemic sclerosis, antisynthetase
syndrome, vasculitis

Hematologic cancer: leukemia, lymphoma

Transplantation: lung, liver, bone marrow

Radiation injury from breast cancer treatment

Common variable immunodeficiency

Association with other interstitial lung diseases: eosinophilic pneumonia,
hypersensitivity pneumonitis, organizing diffuse alveolar damage,
usual interstitial pneumonia

Inflammatory bowel disease: Crohn's disease, ulcerative colitis

Miscellaneous causes

Reaction to other lung processes: abscess, diffuse alveolar hemorrhage,
airway obstruction

Inhalation injury: aspiration, aerosolized textile dye, mustard gas

Epidemiology

- COP has been reported worldwide;
- however, the exact incidence and prevalence are unknown
- As compared with older case series, more recent reports suggest lower rates of diagnosis, perhaps because of increasing recognition of the causes of secondary forms of organizing pneumonia.
- A nationwide retrospective study in Iceland showed that the mean annual incidence of COP was 1.10 cases per 100,000 persons over a 20-year period

Epidemiology

- In a major teaching hospital in Canada, a cumulative prevalence of 6.7 cases per 100,000 hospital admissions was reported
- In registry studies of interstitial lung disease, the prevalence of COP was 5% in one study¹⁷ and 10% in another
- According to 37 published reports from centers around the world, which involved a total of 1490 patients with a confirmed diagnosis of COP, the mean age at diagnosis is 50 to 60 years (range, 17 to 95);

Epidemiology

- COP is rarely reported in children
- The incidence of cases is slightly higher among men than among women (52% among men)
- Approximately 54% of patients with COP have never smoked, and 46% are former or current smokers;
- of former or current smokers, less than 15% reported that they smoked at the time of diagnosis
- It has been suggested that environmental factors have a role in the initiation of COP.

Pathophysiology

- The pathogenesis of organizing pneumonia is poorly defined
- The lung injury appears to occur at a single moment and without major disruption of the lung's architecture. COP is an inflammatory and fibroproliferative process characterized by intraalveolar fibroproliferation that is reversible with (and occasionally without) immunosuppressive or antiinflammatory therapy
- This pattern is in stark contrast to the pattern of other fibrotic processes, especially usual interstitial pneumonia (UIP), which is not reversible

Alveolar Injury

- Early events in organizing pneumonia include localized denudation of the epithelial basal laminae and necrosis of type I alveolar epithelial cells, leading to gaps in the basal lamina
- The alveolar epithelial injury is followed by leakage of plasma proteins, fibrin formation, and migration of inflammatory cells (macrophages, lymphocytes, neutrophils, some eosinophils, and occasionally, plasma cells and mast cells) into the alveolar space

Alveolar Organization

- Fibroblasts are recruited to the alveolar lumen, where they proliferate, differentiate into myofibroblasts, and form the fibroinflammatory buds (Masson's bodies) that are characteristic of organizing pneumonia
- The fibroinflammatory buds are intermixed with a loose connective-tissue matrix that is rich in collagen (especially collagen I), fibronectin, procollagen type III, tenascin C, and proteoglycans

Alveolar Organization

- Protein dysregulation, which involves vascular endothelial growth factor, basic fibroblast growth factor, and matrix metalloproteinases (MMPs), occurs and correlates with the angiogenic activity of the newly formed intraluminal fibromyxoid connective tissue in organizing pneumonia

Remodeling

- The inflammatory cells and fibrin deposits begin to disappear from the alveolar buds and are replaced by myofibroblasts organized in concentric rings alternating with layers of collagen bundles that consist of thin collagen I fibers, thinner fibrils of collagen and procollagen type III, and fibronectin
- The intraalveolar buds are remodeled into the interstitium, and collagen globules are formed

Remodeling

- The collagen globules contain densely arranged collagen fibrils and fibroblasts or myofibroblasts with cytoplasm, which contain actinlike microfilaments and phagocytosed collagen fibrils and are covered by type I alveolar epithelial cells with well-developed epithelial basement membranes
- Alveolar epithelial cells proliferate and restore the continuity of the alveolar capillary membrane
- The integrity and function of the alveolar unit are restored

Remodeling

- In a minority of patients, a fibrosing pattern of organizing pneumonia, characterized by the presence of organizing pneumonia at the initial presentation, followed by nonspecific interstitial pneumonia many months later, has been reported
- The lung parenchymal remodeling is characterized by residual interstitial inflammation and fibrosis throughout the alveolar wall

Remodeling

- The alveolar architecture is preserved, and honeycomb change is uncommon
- In addition, the failure to resorb the intraalveolar buds from the airspace into the interstitium and the failure to form collagen globules may account for the pattern of cicatricial organizing pneumonia (see the discussion below)

Masson's Bodies Versus Fibroblastic Foci

- Several pathological features of organizing pneumonia distinguish it from other fibrotic lung processes such as UIP
- First, the pathological pattern of UIP represents an epithelial-driven disorder associated with a complex interplay of genetic and environmental risk factors and aging-associated processes that involve fibroblast activation, abnormal epithelial and myofibroblast differentiation, extracellular matrix remodeling, and finally, end-stage fibrosis

Masson's Bodies Versus Fibroblastic Foci

- Second, the alveolar epithelial injury with basement-membrane gaps, a crucial event that determines the intraalveolar fibrotic involvement, is less extensive and less severe in organizing pneumonia
- Third, recovery in organizing pneumonia is associated with reepithelialization surrounding the buds of loose connective tissue that contain inflammatory cells and fibroblasts.

Masson's Bodies Versus Fibroblastic Foci

- Regenerating type II pneumocytes are layered in an orderly fashion and often have a flat shape reminiscent of type I pneumocytes in organizing pneumonia, a process that differs from the disturbed or delayed epithelialization in UIP
- This recovery of alveolar epithelial cells, with restoration of the continuity of the alveolar capillary membrane and the sustained integrity of the alveolar unit, appears to be critical for the recovery and repair seen in organizing pneumonia

Masson's Bodies Versus Fibroblastic Foci

- Fourth, although Masson's bodies in organizing pneumonia and fibroblastic foci in UIP share some morphologic features, the outcome of the disease process clearly differs between the two disorders
- In UIP, the fibroblastic foci appear to drive the irreversible fibrosing process, yet the fibromyxoid lesions in organizing pneumonia are reversible
- The rate of fibroblast proliferation is similar in the fibromyxoid lesions in organizing pneumonia and the fibroblastic foci in UIP. However, the apoptotic activity is increased in the intraalveolar buds in organizing pneumonia as compared with UIP.

Masson's Bodies Versus Fibroblastic Foci

- Fifth, the production, deposition, and proteolysis of the extracellular matrix (ECM) differ between UIP and organizing pneumonia
- MMPs and tissue inhibitors of metalloproteinases (TIMPs) are known to regulate remodeling of the ECM
- The gelatinolytic activity of MMP-2 is significantly greater in organizing pneumonia than in normal lung tissues and UIP

Masson's Bodies Versus Fibroblastic Foci

- In UIP, the pulmonary structures are extensively remodeled and there is a predominance of TIMP-2, which suggests a role in promoting the irreversible deposition of ECM in the intraalveolar spaces
- Thus, the difference in the balance between proliferation and apoptosis in organizing pneumonia and UIP and the presence of MMPs play key roles in the reversibility of the fibrotic lesions of organizing pneumonia.

Masson's Bodies Versus Fibroblastic Foci

- Finally, in UIP, the lung parenchyma is contracted and mechanically distorted by continued deposition of connective tissue and alveolar collapse
- Such deposition and alveolar collapse contribute to the permanent tissue remodeling observed in this disorder

Normal alveolus



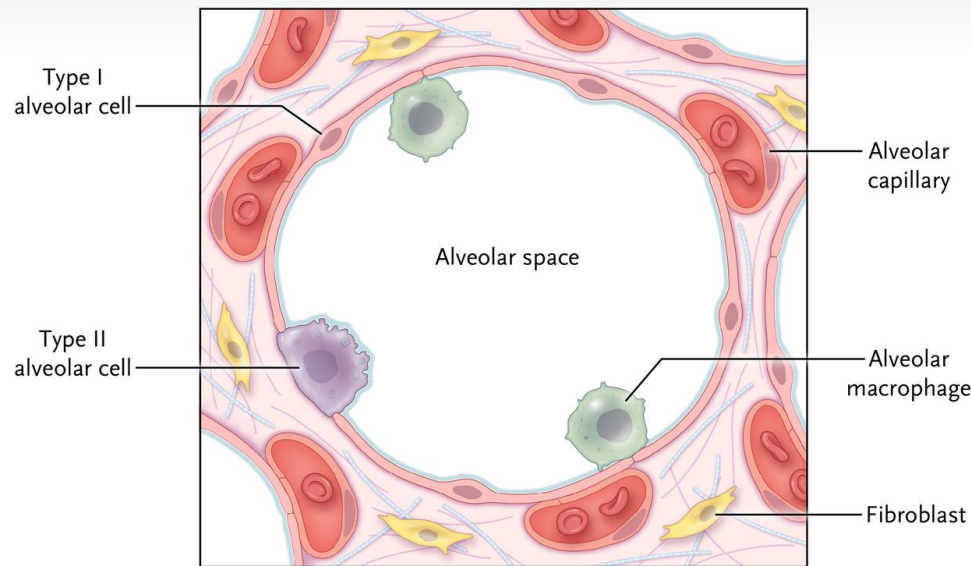

Reversible fibroproliferation (organizing pneumonia)



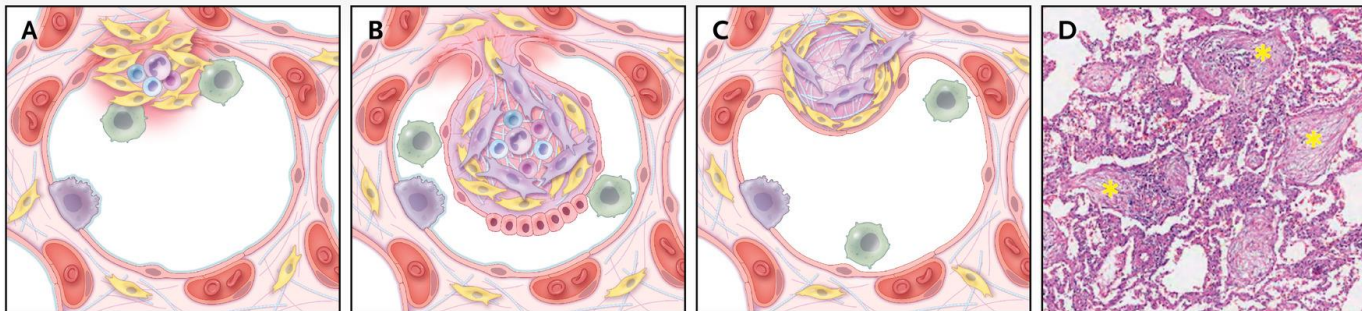

Progressive fibrosis (UIP)

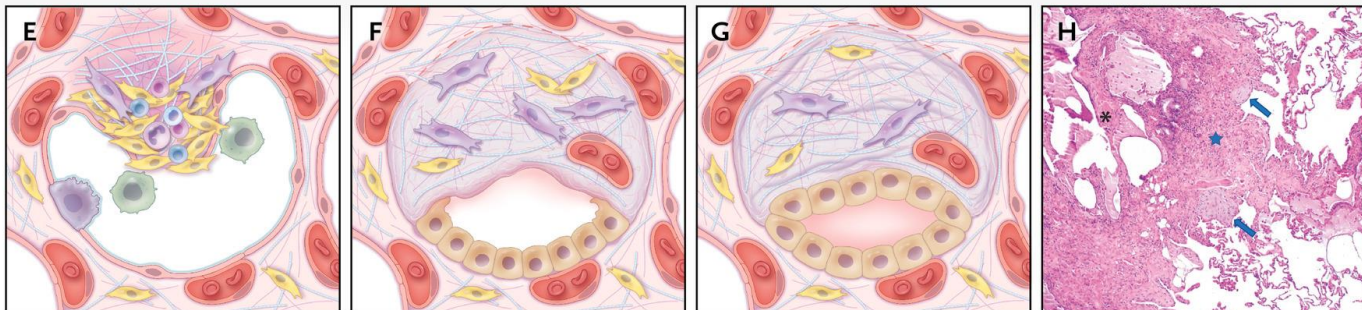

Figure 1 (facing page). Pathobiology of Reversible Fibroproliferation in Organizing Pneumonia and Progressive Fibrosis in Usual Interstitial Pneumonia (UIP).

Shown at the top is a normal alveolus. Panel A shows alveolar injury in organizing pneumonia. Epithelial cell injury with denudation of the epithelial basal laminae leads to gaps, followed by leakage of plasma proteins, fibrin formation, and migration of inflammatory cells into the alveolar space. Panel B shows alveolar organization. The inflammatory cells and fibrin deposits do not obliterate the alveolar spaces, and they disappear from the alveolar buds. Activation, proliferation, and migration of the fibroblasts within the alveolar lumen through gaps in the basal lamina lead to the formation of fibroinflammatory buds (Masson's bodies). Capillaries, small fibroblasts (yellow), and myofibroblasts (lavender) in these edematous alveolar buds express a predominance of matrix metalloproteinases. Panel C shows remodeling. As resolution begins, fibroinflammatory buds are replaced by myofibroblasts organized in concentric rings alternating with layers of collagen bundles. The polyps are incorporated into the alveolar walls, and the collagen bundles (collagen globules) are covered with type I alveolar epithelial cells. These cells proliferate and restore the continuity of the alveolar capillary membrane and the integrity of the alveolar unit. The photomicrograph in Panel D (hematoxylin and eosin) shows the histologic features of organizing pneumonia at high magnification. Several polypoid intraluminal plugs of loose connective tissue are evident (asterisks). Mild, chronic inflammation is present in the alveolar walls. Panel E shows the effects of alveolar injury in UIP. Recurrent epithelial cell microinjuries result in increased vascular permeability to proteins (e.g., fibrinogen and fibronectin), causing the formation of a provisional matrix (wound clot). This is followed by bronchiolar and alveolar epithelial cell migration and proliferation into the intraalveolar space. Panel F shows the microenvironment of alveolar organization. Epithelial cells are abnormally activated and produce diverse growth factors and chemokines, which induce the migration of resident fibroblasts and bone marrow-derived progenitors of fibroblasts (fibrocytes) to the sites where the microinjuries are occurring. In addition, Panel G shows alveolar fibrosis, with differentiation of fibroblasts (yellow) to myofibroblasts (lavender) that accumulate in small collections and persist in the focus because of resistance to apoptosis. In the foci, myofibroblasts secrete excessive amounts of extracellular matrix proteins — mainly, fibrillar collagens — and express a predominance of tissue inhibitor of metalloproteinase 2. Alveolar collapse and progressive abnormal lung remodeling lead to cysts of various sizes surrounded by fibrosis with hyperplastic or bronchiolar-type epithelium (honeycombing). The photomicrograph in Panel H (hematoxylin and eosin) shows the histologic features of UIP at high magnification. Fibroblastic foci of loose, organizing connective tissue (arrows) are juxtaposed against marked fibrosis, which consist of dense collagenous scarring with remodeling of the lung architecture (star) and cystic changes (honeycombing) (black asterisk). An area of normal lung is present in the upper right portion of the panel.

Clinical Presentation

- COP is often suspected when patients with a presumed diagnosis of infectious pneumonia do not have a response to antibiotic treatment
- Symptoms of COP are often subacute and can emerge over a period of several weeks to several months
- Patients are often able to remember with some precision when their illness began

Clinical Presentation

- Common symptoms include dry cough (in 71% of reported cases) and dyspnea (in 62% of reported cases) that is mild to moderate and worsened by exertion
- Influenza-like symptoms (i.e., nasal congestion, headache, chills and sweats, sore throat, cough, fatigue, myalgia, and fever) have been reported in 10 to 15% of cases. Fever is present in 44% of cases of COP
- The incidence of hemoptysis is very low (<5%).

Clinical Presentation

- The most common finding on physical examination is inspiratory crackles (in 60% of reported cases)
- Clubbing is rare (reported in <3% of cases)
- The physical examination is normal in less than 5% of patients with COP

DIAGNOSTIC EVALUATION

Diagnostic Evaluation

- A multidisciplinary approach, combining clinical, radiologic, and pathological expertise, is necessary to make the diagnosis of COP

Laboratory Testing

- The results of laboratory tests are nonspecific in patients with COP
- However, inflammatory markers such as the erythrocyte sedimentation rate, C-reactive protein level, and leukocyte count are frequently elevated
- Patients with organizing pneumonia may present weeks to months before the development of an associated connective-tissue disorder

Laboratory Testing

- Therefore, testing for these diseases (e.g., tests for antinuclear antibody, rheumatoid factor, anti–cyclic citrullinated peptide, creatine kinase, antitopoisomerase [anti–Scl-70] antibody, anticentromere antibody, anti–double-stranded DNA antibody, and anti-Jo-1 and other antisynthetase antibodies) is appropriate when a connective-tissue disorder is suspected

Pulmonary-Function Testing

- Pulmonary-function tests often show a restrictive ventilatory defect and a reduced diffusing capacity for carbon monoxide
- Lung volumes are normal in up to 25% of patients with COP
- Airflow obstruction is not a feature, except among patients who have been or are smokers

Pulmonary-Function Testing

- The lungs are stiff and noncompliant at diagnosis and return to normal in patients who have a response to treatment
- Arterial hypoxemia at rest and during exercise is common

Radiologic Studies

- The radiologic findings in COP are diverse. The manifestations of COP on a chest radiograph are typically distinctive, with bilateral opacities that are patchy or diffuse and consolidative or hazy, in the presence of normal lung volumes

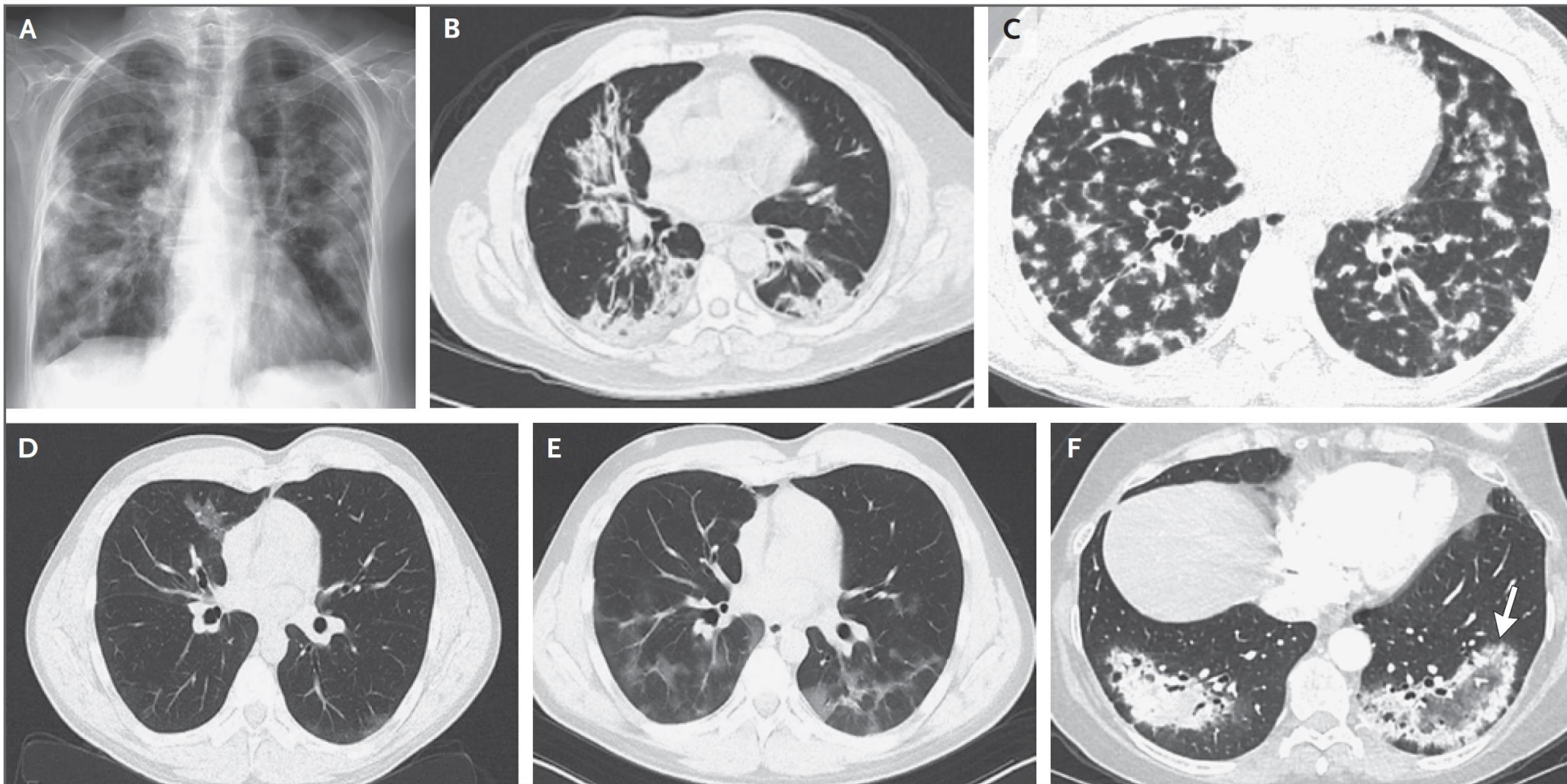

Figure 2. Chest Radiograph and High-Resolution CT Images Showing Various Cryptogenic Organizing Pneumonia (COP) Patterns.

The posteroanterior radiograph of the chest in Panel A shows bilateral, diffuse, consolidative opacities in the presence of normal lung volumes. The high-resolution CT (HRCT) scan of the chest in Panel B shows peripheral and multifocal consolidation in the middle and lower lobes. The HRCT scan in Panel C shows diffuse peripheral nodules. The HRCT scans in Panels D and E show migratory opacities: a patchy, ground-glass opacity in the right upper lobe (Panel D) and new areas of patchy, ground-glass opacities in the same patient 1 month later (Panel E). The HRCT scan in Panel F shows the reversed halo, or atoll, sign, characterized by a rim of consolidation with more central clearing or ground-glass opacities (arrow).

Radiologic Studies

- The extent and severity of the process are much more evident on high-resolution computed tomographic (CT) lung scans, which often reveal more extensive disease than can be seen on a review of the plain chest radiograph
- The predominant pattern on high-resolution CT studies is peripheral and multifocal consolidation (with or without air bronchograms)
- The findings may be unilateral or bilateral
- The lesions are found in all lung zones, with a slightly predominant subpleural and lower-lung-zone distribution

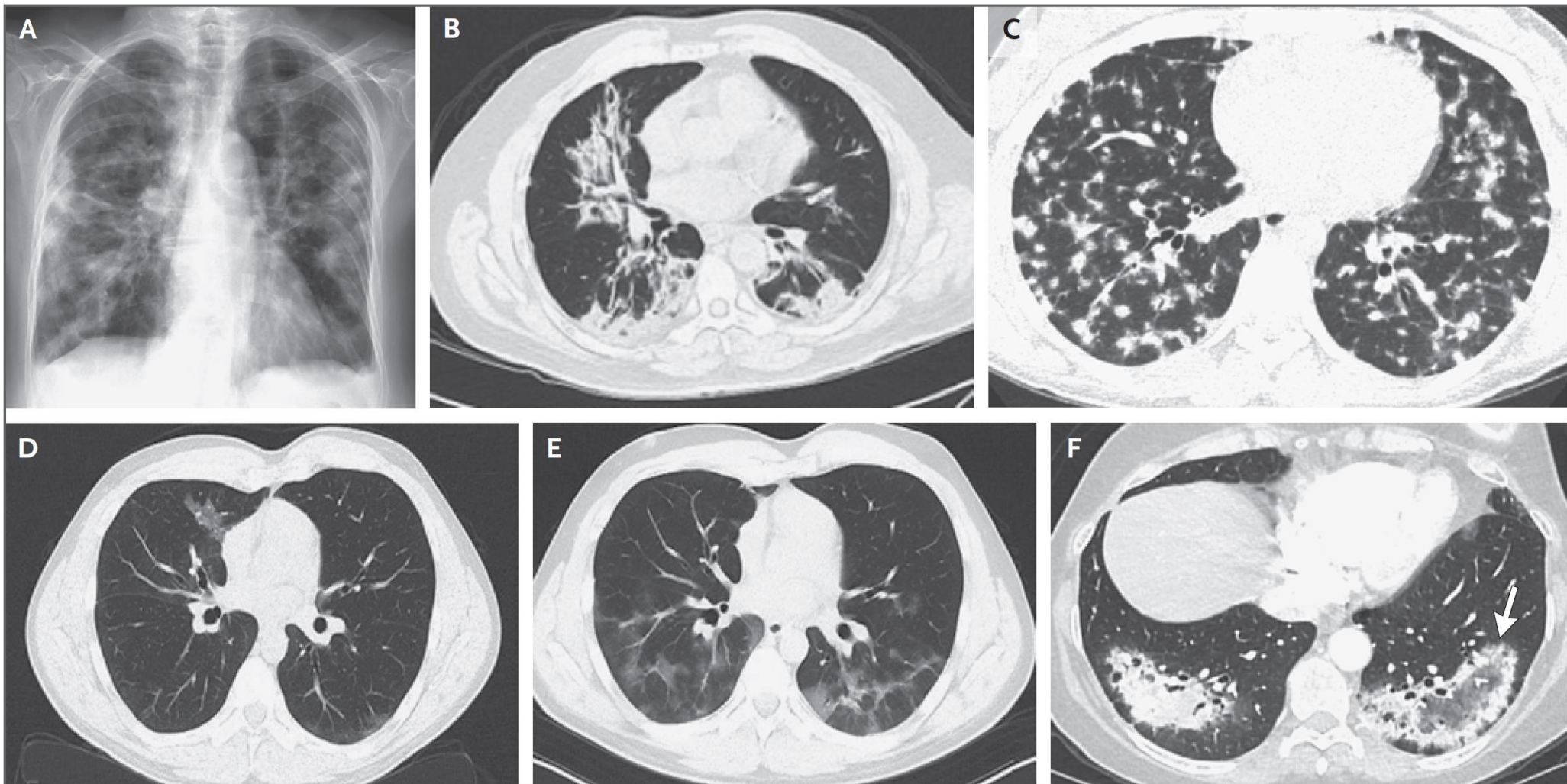

Figure 2. Chest Radiograph and High-Resolution CT Images Showing Various Cryptogenic Organizing Pneumonia (COP) Patterns.

The posteroanterior radiograph of the chest in Panel A shows bilateral, diffuse, consolidative opacities in the presence of normal lung volumes. The high-resolution CT (HRCT) scan of the chest in Panel B shows peripheral and multifocal consolidation in the middle and lower lobes. The HRCT scan in Panel C shows diffuse peripheral nodules. The HRCT scans in Panels D and E show migratory opacities: a patchy, ground-glass opacity in the right upper lobe (Panel D) and new areas of patchy, ground-glass opacities in the same patient 1 month later (Panel E). The HRCT scan in Panel F shows the reversed halo, or atoll, sign, characterized by a rim of consolidation with more central clearing or ground-glass opacities (arrow).

Radiologic Studies

- Other radiologic findings include ground-glass opacities
- nodules that are approximately 8 mm in diameter, arranged in a well-defined acinar pattern, or smaller nodules in a more subtle, poorly defined pattern⁷⁴ (Figure 2C);
- a peribronchovascular pattern, with areas of consolidation surrounding the bronchovascular bundles;
- a linear and bandlike pattern, with subpleural opacities that are parallel or perpendicular to the pleura^{73,74}; and focal lesions

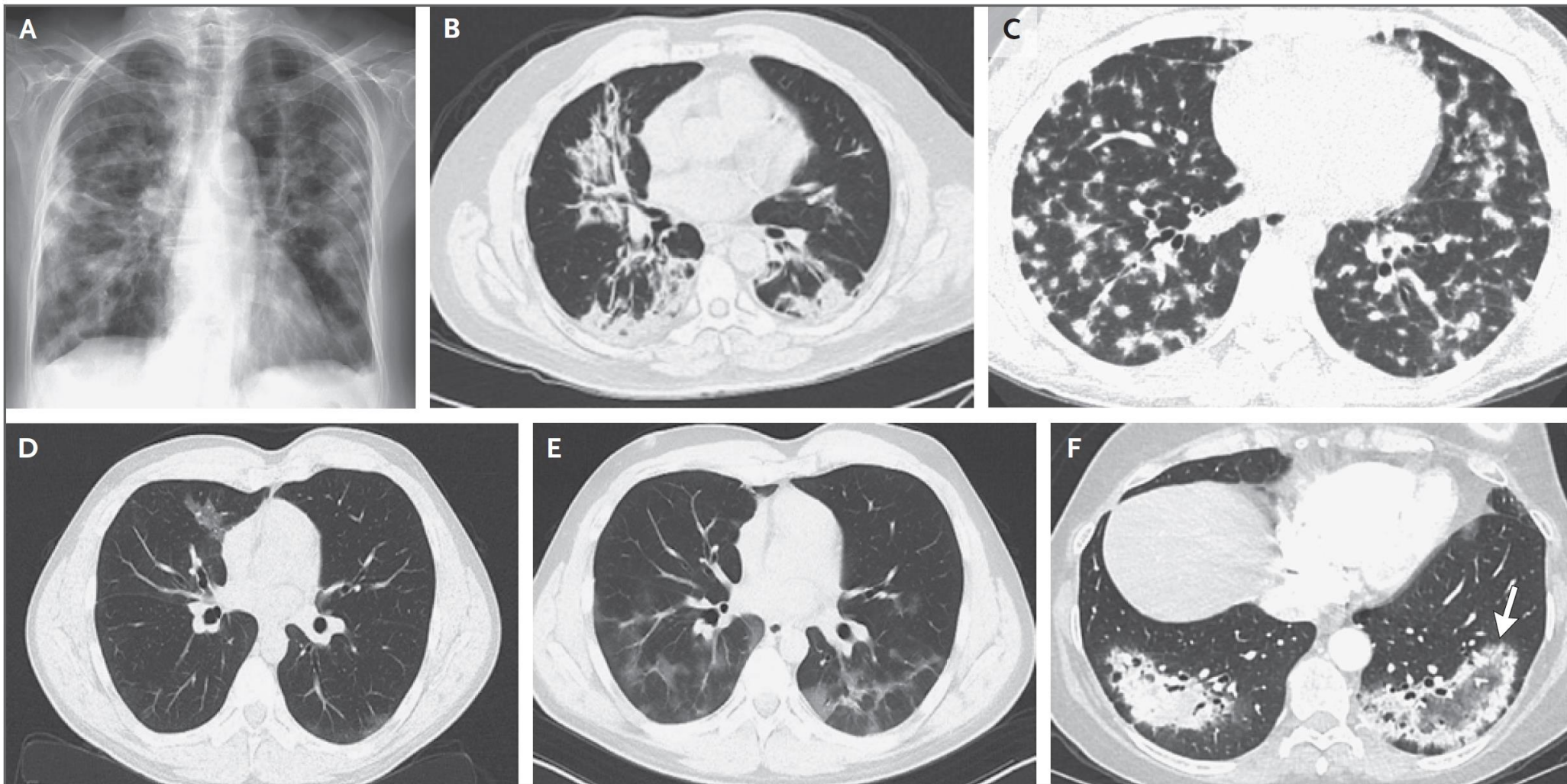

Figure 2. Chest Radiograph and High-Resolution CT Images Showing Various Cryptogenic Organizing Pneumonia (COP) Patterns.

The posteroanterior radiograph of the chest in Panel A shows bilateral, diffuse, consolidative opacities in the presence of normal lung volumes. The high-resolution CT (HRCT) scan of the chest in Panel B shows peripheral and multifocal consolidation in the middle and lower lobes. The HRCT scan in Panel C shows diffuse peripheral nodules. The HRCT scans in Panels D and E show migratory opacities: a patchy, ground-glass opacity in the right upper lobe (Panel D) and new areas of patchy, ground-glass opacities in the same patient 1 month later (Panel E). The HRCT scan in Panel F shows the reversed halo, or atoll, sign, characterized by a rim of consolidation with more central clearing or ground-glass opacities (arrow).

Radiologic Studies

- Occasionally, the lesions are distributed in a perilobular pattern, characterized by poorly defined, bowed, or polygonal opacities, and are predominantly subpleural and surrounded by aerated lung.
- Radiologic abnormalities can also be manifested as migratory opacities with areas of spontaneous regression and new areas of consolidation (Figure 2D and 2E)

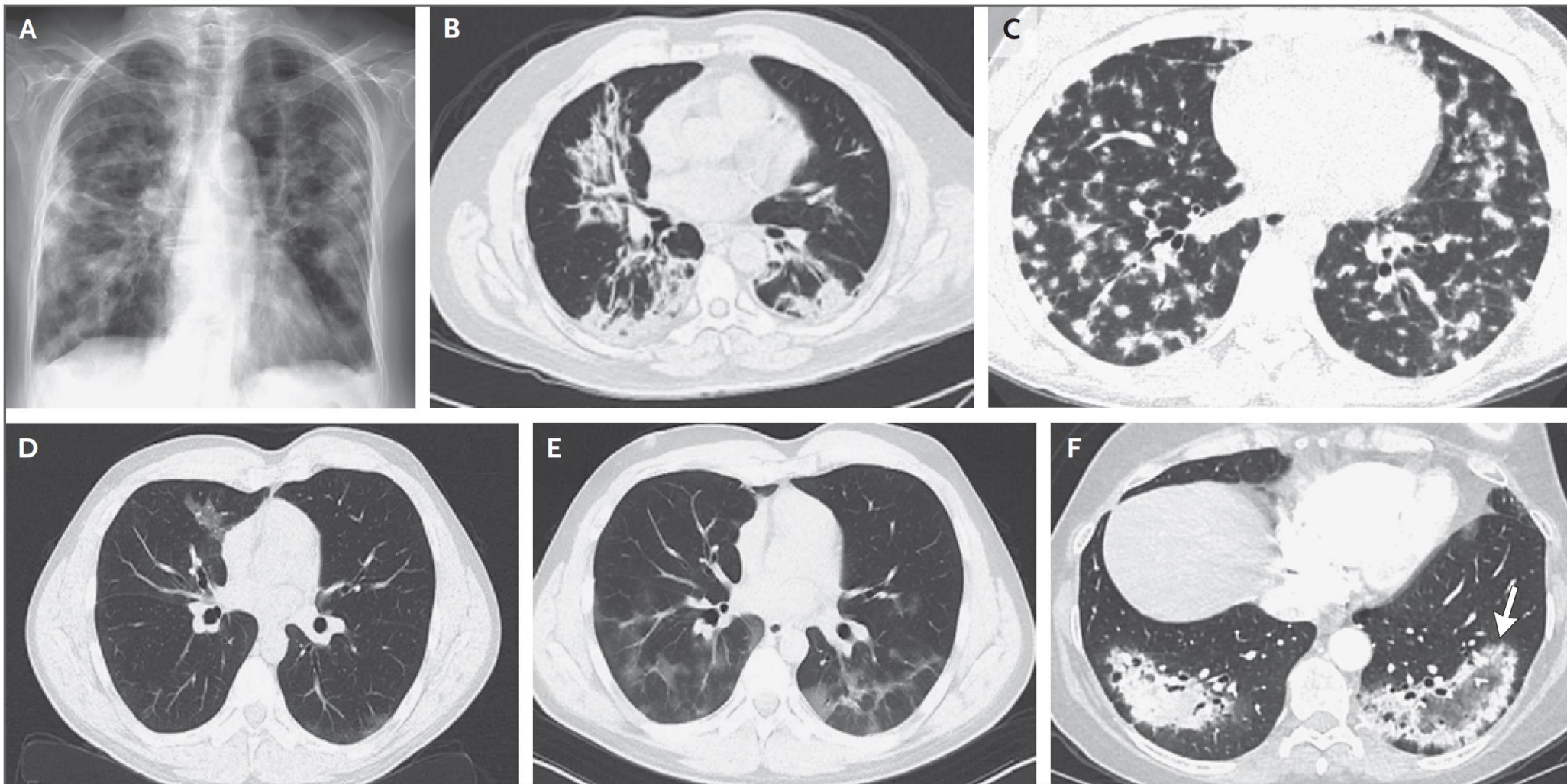

Figure 2. Chest Radiograph and High-Resolution CT Images Showing Various Cryptogenic Organizing Pneumonia (COP) Patterns.

The posteroanterior radiograph of the chest in Panel A shows bilateral, diffuse, consolidative opacities in the presence of normal lung volumes. The high-resolution CT (HRCT) scan of the chest in Panel B shows peripheral and multifocal consolidation in the middle and lower lobes. The HRCT scan in Panel C shows diffuse peripheral nodules. The HRCT scans in Panels D and E show migratory opacities: a patchy, ground-glass opacity in the right upper lobe (Panel D) and new areas of patchy, ground-glass opacities in the same patient 1 month later (Panel E). The HRCT scan in Panel F shows the reversed halo, or atoll, sign, characterized by a rim of consolidation with more central clearing or ground-glass opacities (arrow).

Radiologic Studies

- The reversed halo (or atoll) sign, characterized by a rim of consolidation with more central clearing or ground-glass opacities, is observed in less than 5% of cases and appears to be relatively specific for organizing pneumonia (Figure 2F)

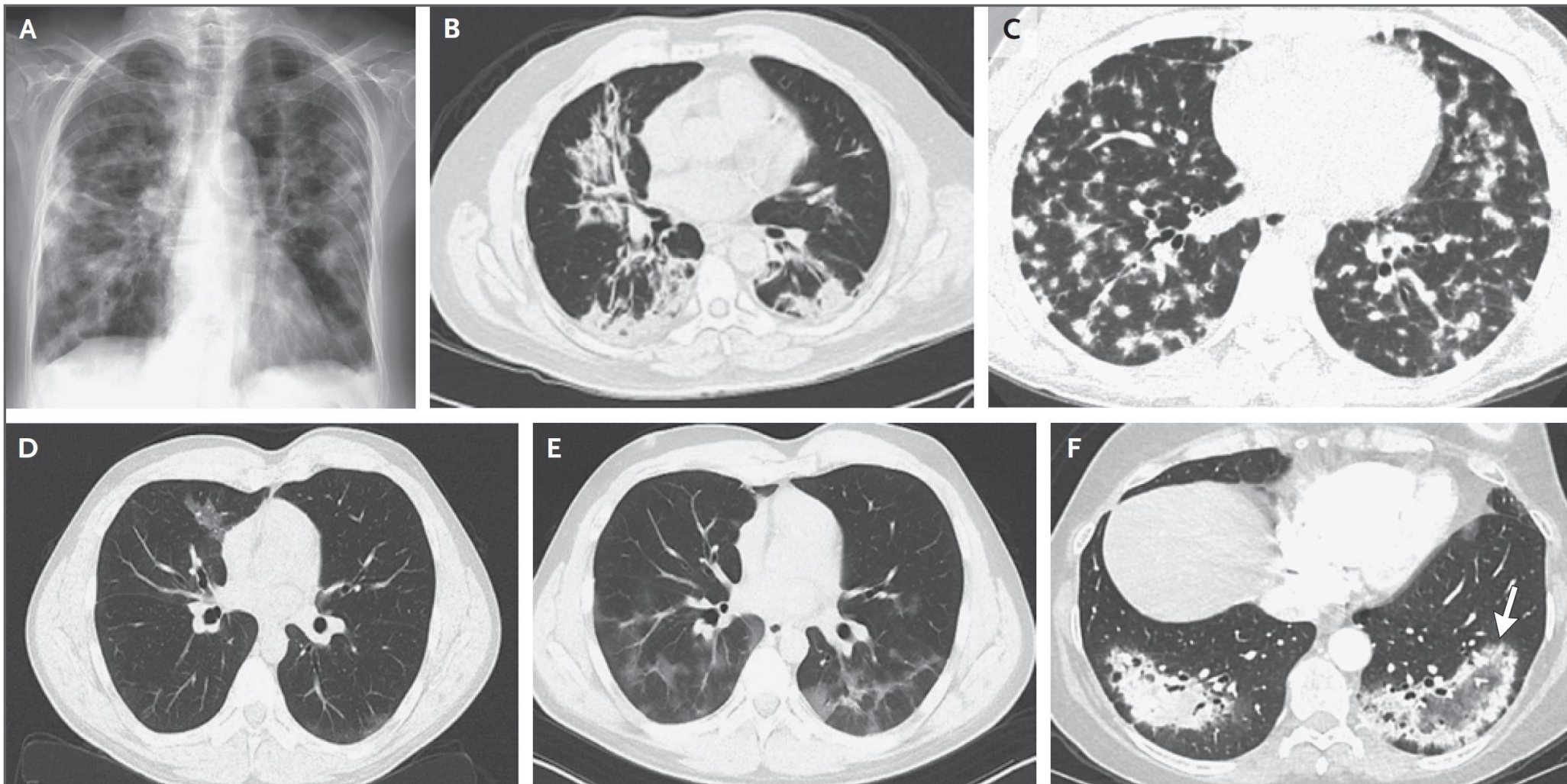

Figure 2. Chest Radiograph and High-Resolution CT Images Showing Various Cryptogenic Organizing Pneumonia (COP) Patterns.

The posteroanterior radiograph of the chest in Panel A shows bilateral, diffuse, consolidative opacities in the presence of normal lung volumes. The high-resolution CT (HRCT) scan of the chest in Panel B shows peripheral and multifocal consolidation in the middle and lower lobes. The HRCT scan in Panel C shows diffuse peripheral nodules. The HRCT scans in Panels D and E show migratory opacities: a patchy, ground-glass opacity in the right upper lobe (Panel D) and new areas of patchy, ground-glass opacities in the same patient 1 month later (Panel E). The HRCT scan in Panel F shows the reversed halo, or atoll, sign, characterized by a rim of consolidation with more central clearing or ground-glass opacities (arrow).

Radiologic Studies

- Small pleural effusions have been reported in rare cases
- On follow-up high-resolution CT, the finding of consolidation is associated with partial or complete resolution of the parenchymal abnormalities, whereas reticular opacities may be persistent or progressive
- A progressive fibrotic pattern and honeycombing changes are very rarely seen
- Despite the variation in radiologic findings, the presence of bilateral alveolar opacities in a relevant clinical context can support a diagnosis of organizing pneumonia

Bronchoalveolar Lavage Analysis

- Analysis of a bronchoalveolar lavage (BAL) specimen is recommended if COP is suspected, in order to rule out infection and other disorders, such as eosinophilic pneumonia and alveolar hemorrhage
- Cellular analysis of a BAL specimen often shows a lymphocytic alveolitis associated with an increase in neutrophil and eosinophil counts
- However, the presence of these cell types should prompt an investigation for secondary causes of organizing pneumonia (e.g., hypersensitivity pneumonitis, infection, and eosinophilic pneumonia). Normalization of BAL findings lags behind improvements in clinical and radiologic findings

Histopathological Assessment

- COP can often be managed without histopathological confirmation. In some cases, however, tissue studies may be needed to confirm the diagnosis
- The decision to perform a biopsy should be guided by a multidisciplinary discussion
- Histologic changes may suggest an underlying cause of secondary organizing pneumonia (e.g., aspiration, vasculitis, or infections)
- In cases managed without a biopsy, if the clinical follow-up is not consistent with the diagnosis of COP, the diagnosis should be reevaluated, and a biopsy may be necessary.

Histopathological Assessment

- Histopathological examination of a lung-biopsy specimen from a patient with COP reveals intraluminal plugs of loose connective tissue that involve alveolar spaces and alveolar ducts and may also involve bronchioles (Figure 3A and 3B).

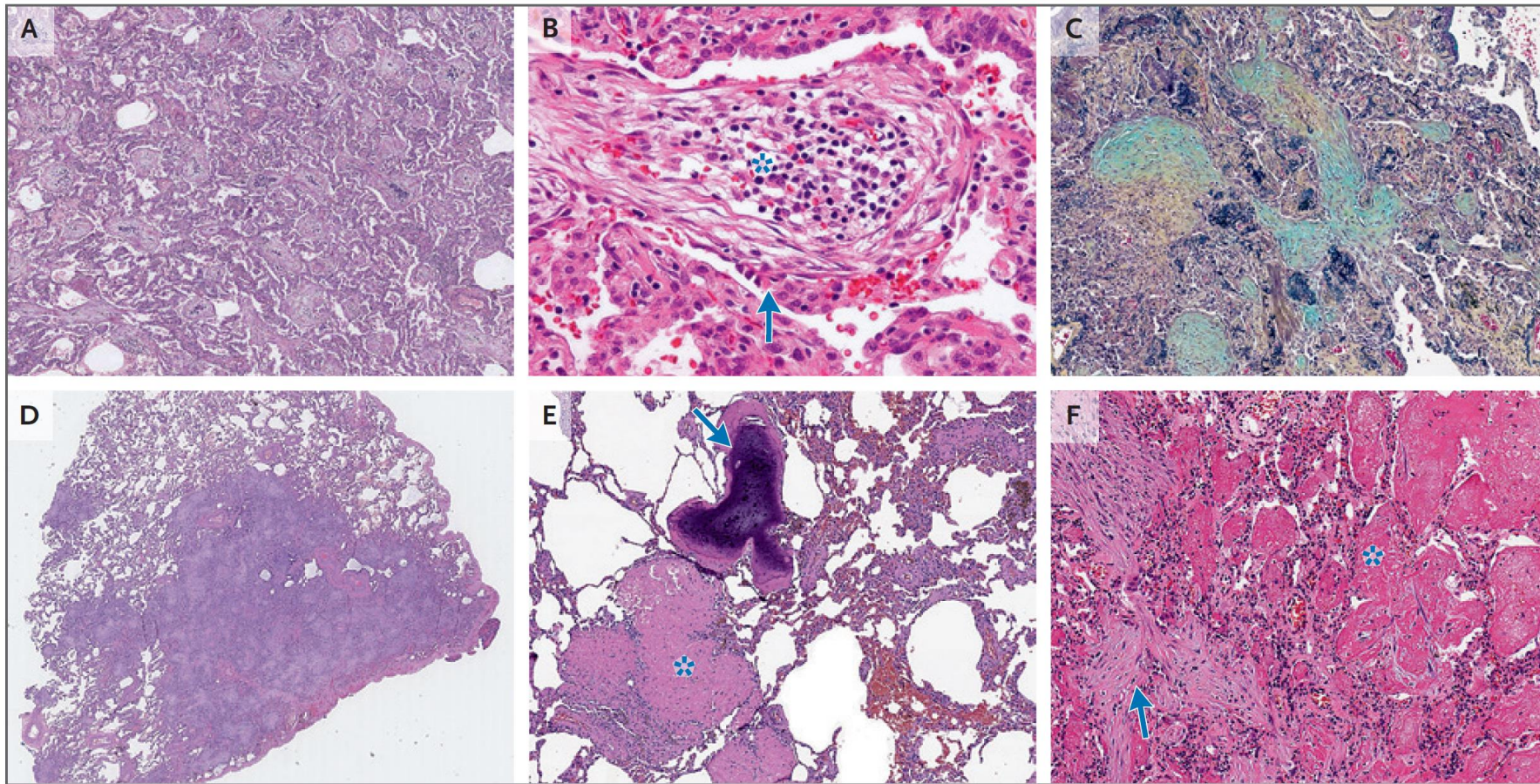

Figure 3. Histopathological Features of COP.

The low-magnification photomicrograph in Panel A (hematoxylin and eosin) shows multiple variously shaped, intraluminal plugs of loose connective tissue. The intervening alveolar walls show mild thickening by an inflammatory infiltrate, but the lung architecture is otherwise preserved, without features of established fibrosis. The high-magnification photomicrograph in Panel B (hematoxylin and eosin) shows an intraluminal fibromyxoid lesion with a cluster of inflammatory cells (asterisk), and regenerating epithelial cells, some with a flat shape that is consistent with type 1 pneumocytes, cover the surface of the bud (arrow). The high-magnification photomicrograph in Panel C (pentachrome stain) shows an intraluminal plug of loose connective tissue (green) that extends from one alveolus to the adjacent one through the pores of Kohn (butterfly pattern). Mild inflammation is present in the alveolar walls and surrounding parenchyma. The low-magnification photomicrograph in Panel D (hematoxylin and eosin) shows a focal organizing pneumonia lesion that was surgically resected. The low-magnification photomicrograph in Panel E (hematoxylin and eosin) shows cicatricial organizing pneumonia with densely hyalinized and fibrotic luminal plugs (asterisk) and metaplastic bone formation (arrow) associated with preservation of the underlying lung architecture. The high-magnification photomicrograph in Panel F (hematoxylin and eosin) shows acute fibrinous and organizing pneumonia characterized by intraalveolar fibrin in the form of balls (asterisk) and intraluminal fibromyxoid lesions of organizing pneumonia (arrow).

Histopathological Assessment

- The underlying architecture of the lung is preserved
- The intraluminal plugs of loose connective tissue are often connected to alveolar walls by narrow stalks and extend from one alveolus to the adjacent one through the pores of Kohn, giving rise to a characteristic butterfly pattern (Figure 3C).

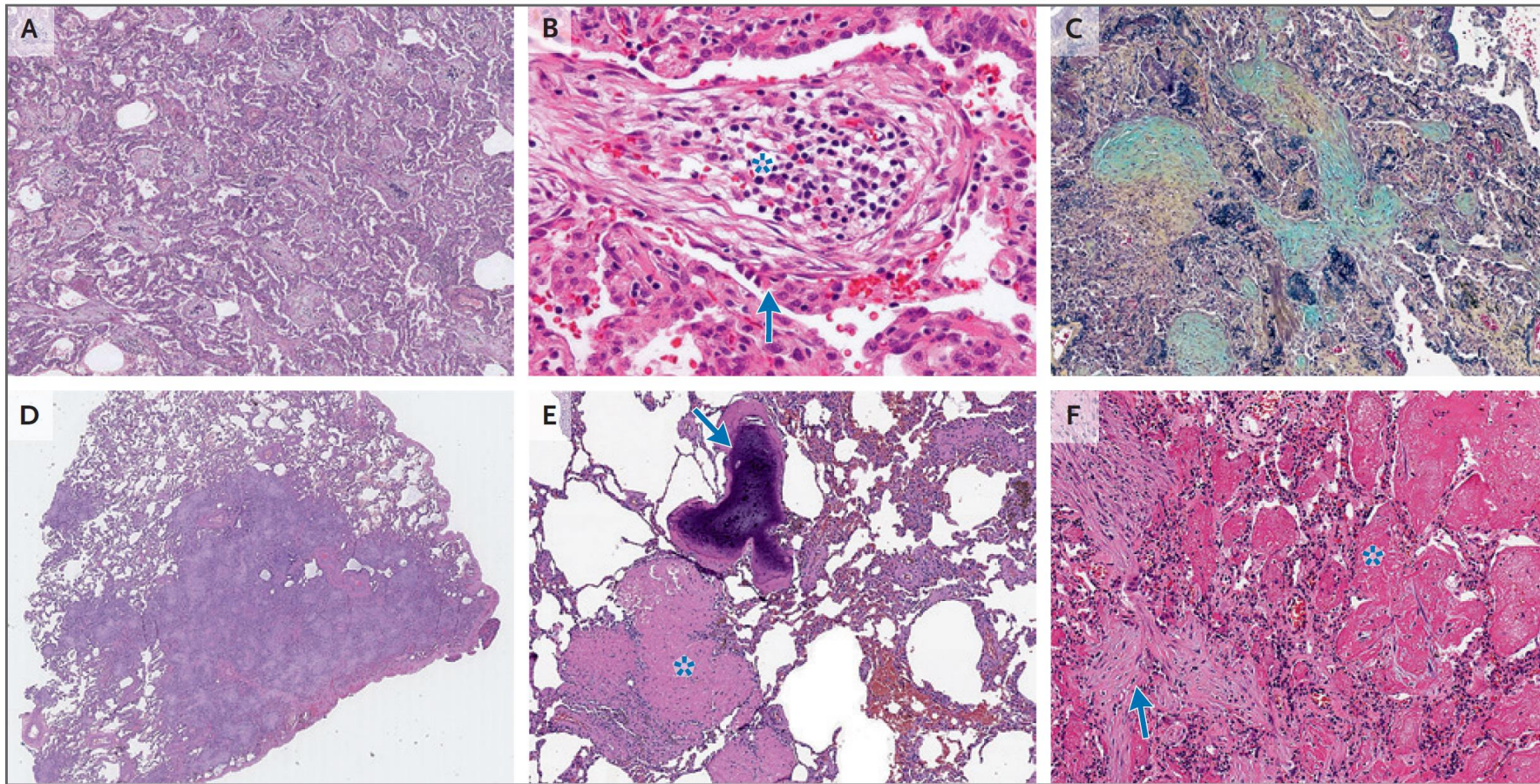

Figure 3. Histopathological Features of COP.

The low-magnification photomicrograph in Panel A (hematoxylin and eosin) shows multiple variously shaped, intraluminal plugs of loose connective tissue. The intervening alveolar walls show mild thickening by an inflammatory infiltrate, but the lung architecture is otherwise preserved, without features of established fibrosis. The high-magnification photomicrograph in Panel B (hematoxylin and eosin) shows an intraluminal fibromyxoid lesion with a cluster of inflammatory cells (asterisk), and regenerating epithelial cells, some with a flat shape that is consistent with type 1 pneumocytes, cover the surface of the bud (arrow). The high-magnification photomicrograph in Panel C (pentachrome stain) shows an intraluminal plug of loose connective tissue (green) that extends from one alveolus to the adjacent one through the pores of Kohn (butterfly pattern). Mild inflammation is present in the alveolar walls and surrounding parenchyma. The low-magnification photomicrograph in Panel D (hematoxylin and eosin) shows a focal organizing pneumonia lesion that was surgically resected. The low-magnification photomicrograph in Panel E (hematoxylin and eosin) shows cicatricial organizing pneumonia with densely hyalinized and fibrotic luminal plugs (asterisk) and metaplastic bone formation (arrow) associated with preservation of the underlying lung architecture. The high-magnification photomicrograph in Panel F (hematoxylin and eosin) shows acute fibrinous and organizing pneumonia characterized by intraalveolar fibrin in the form of balls (asterisk) and intraluminal fibromyxoid lesions of organizing pneumonia (arrow).

Histopathological Assessment

- Mild, chronic inflammation (involving lymphocytes and plasma cells, for example) may be present in the alveolar walls
- However, a finding of prominent interstitial chronic inflammation (involving neutrophils or eosinophils), poorly formed granulomas, peribronchiolar metaplasia, lymphoid aggregates, vasculitis, interstitial fibrosis, or microscopic honeycombing should suggest an alternative diagnosis

Histopathological Assessment

- The histologic pattern of organizing pneumonia can be recognized in small biopsy specimens such as transbronchial or core biopsy specimens
- However, the smaller the specimen, the more difficult it is to identify all the features of the pattern
- Moreover, sampling problems are more likely with small specimens

Histopathological Assessment

- For this reason, correlation of the findings in lung-biopsy specimens, including surgical specimens, with CT findings is important to help determine whether the biopsy specimen is representative of the interstitial process.
- Microscopic examination of small biopsy specimens with the use of serial step sectioning has been proposed as a way to increase the chance of detecting the organizing pneumonia pattern

VARIANTS

Focal Organizing Pneumonia

- Focal organizing pneumonia is relatively rare (diagnosed in <15% of patients with COP), and patients are often asymptomatic (Figure 3D)
- Surgical resection of a solitary lesion is usually curative
- Focal organizing pneumonia must be distinguished from lung cancer.

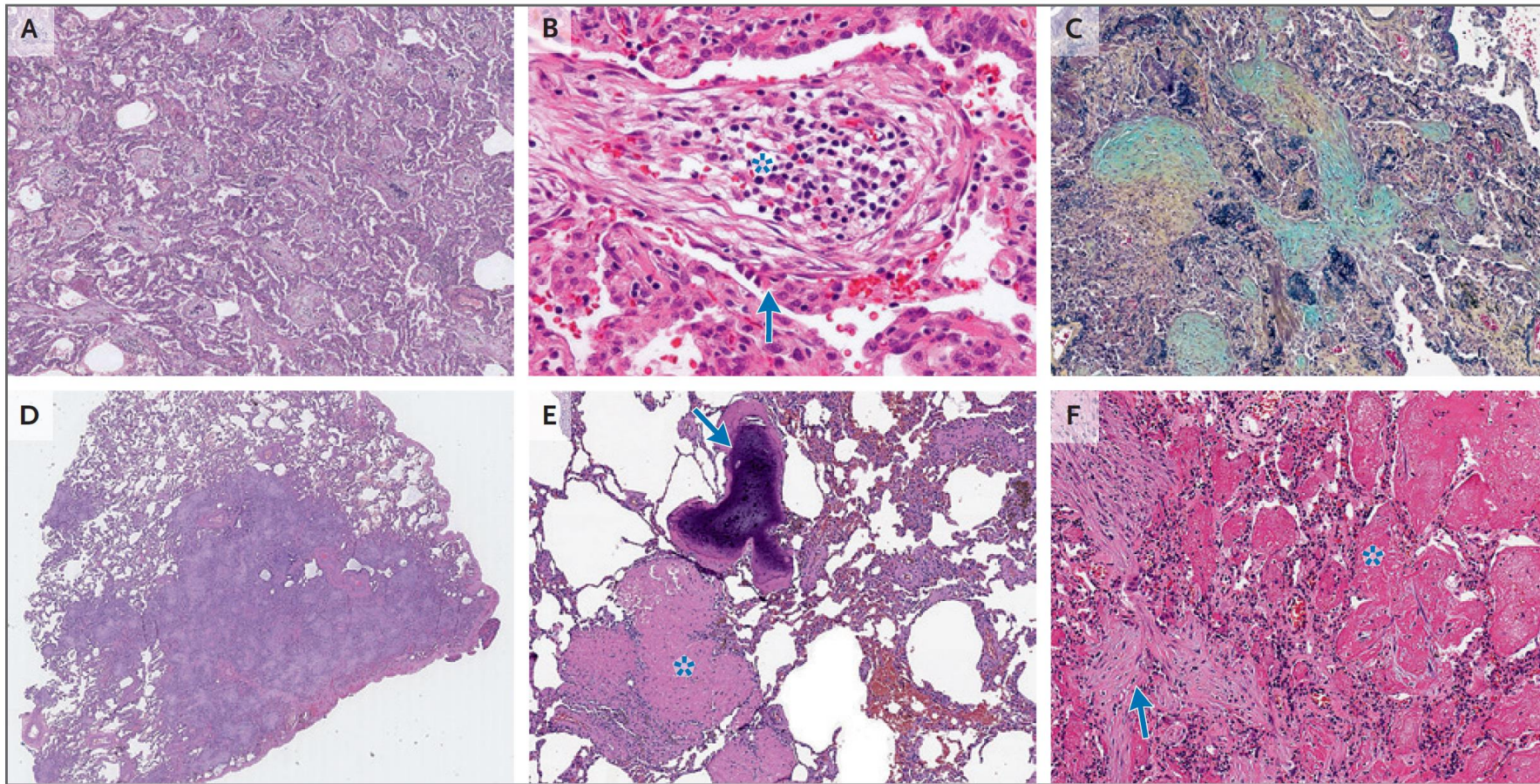

Figure 3. Histopathological Features of COP.

The low-magnification photomicrograph in Panel A (hematoxylin and eosin) shows multiple variously shaped, intraluminal plugs of loose connective tissue. The intervening alveolar walls show mild thickening by an inflammatory infiltrate, but the lung architecture is otherwise preserved, without features of established fibrosis. The high-magnification photomicrograph in Panel B (hematoxylin and eosin) shows an intraluminal fibromyxoid lesion with a cluster of inflammatory cells (asterisk), and regenerating epithelial cells, some with a flat shape that is consistent with type 1 pneumocytes, cover the surface of the bud (arrow). The high-magnification photomicrograph in Panel C (pentachrome stain) shows an intraluminal plug of loose connective tissue (green) that extends from one alveolus to the adjacent one through the pores of Kohn (butterfly pattern). Mild inflammation is present in the alveolar walls and surrounding parenchyma. The low-magnification photomicrograph in Panel D (hematoxylin and eosin) shows a focal organizing pneumonia lesion that was surgically resected. The low-magnification photomicrograph in Panel E (hematoxylin and eosin) shows cicatricial organizing pneumonia with densely hyalinized and fibrotic luminal plugs (asterisk) and metaplastic bone formation (arrow) associated with preservation of the underlying lung architecture. The high-magnification photomicrograph in Panel F (hematoxylin and eosin) shows acute fibrinous and organizing pneumonia characterized by intraalveolar fibrin in the form of balls (asterisk) and intraluminal fibromyxoid lesions of organizing pneumonia (arrow).

Fulminant Disease

- A subset of patients with organizing pneumonia present with a rapidly progressive clinical course (e.g., requiring high-flow supplemental oxygen and progressing to mechanical ventilation)
- In such cases, it is important to rule out a secondary cause, especially infection, connective-tissue disease, autoimmune disease, exposure to drugs or environmental agents, diffuse alveolar damage, or acute exacerbation of interstitial lung disease
- After infection has been ruled out, intravenous glucocorticoid therapy is recommended
- Respiratory failure is the primary cause of death, which usually occurs within 30 to 50 days after hospitalization

Cicatricial Organizing Pneumonia

- In a subset of cases of organizing pneumonia, the airspaces are filled with loose, fibromyxoid connective tissue associated with the formation of intraluminal, dense eosinophilic fibrosis and preservation of the underlying lung architecture
- Areas of linear fibrous bands and metaplastic bone formation in the lung parenchyma (dendriform ossification) may be present (Figure 3E)
- The cicatricial variant appears to be predictive of fibrotic nonspecific interstitial pneumonia, which is a more recalcitrant form of organizing pneumonia that should be morphologically separated from classic COP.

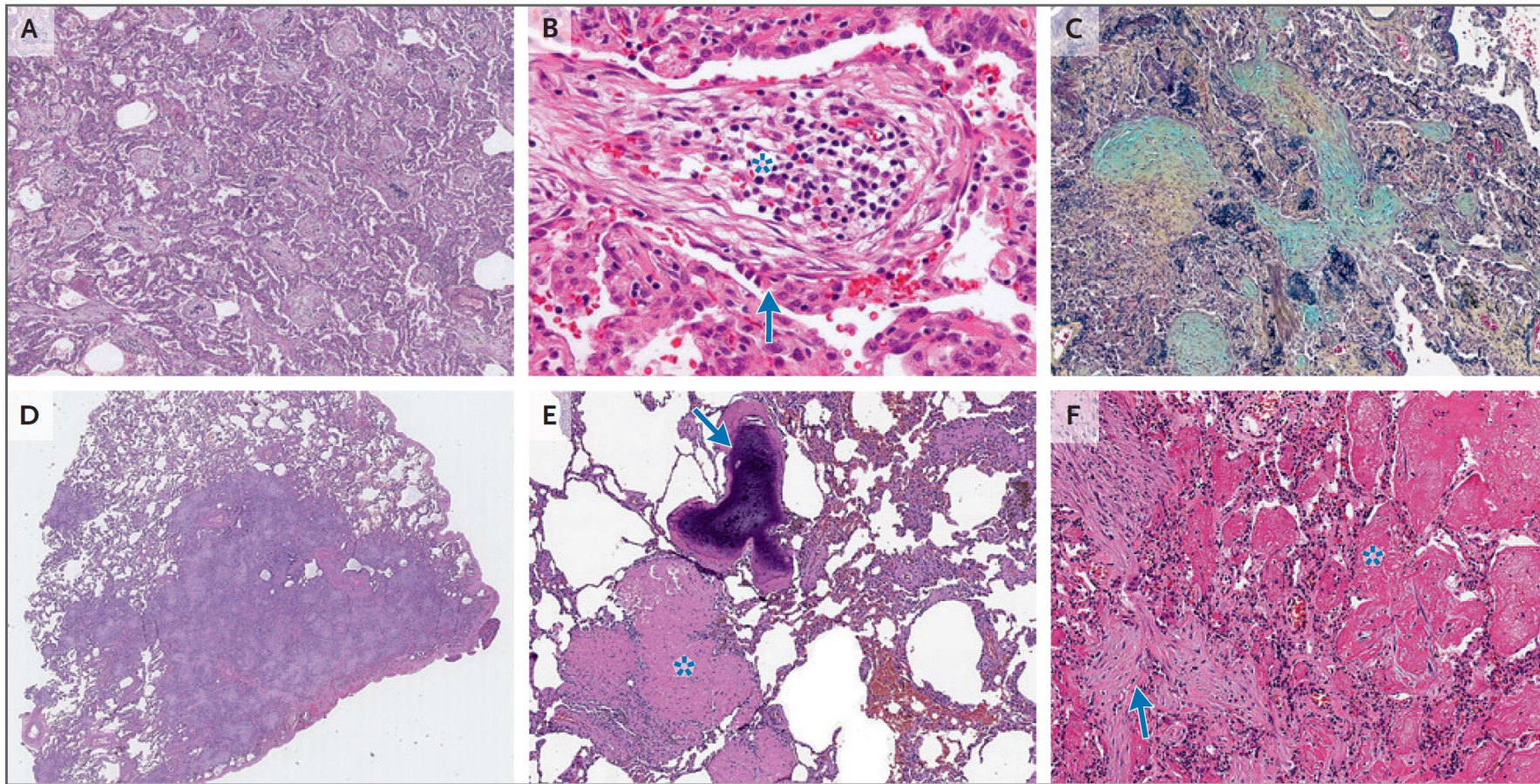

Figure 3. Histopathological Features of COP.

The low-magnification photomicrograph in Panel A (hematoxylin and eosin) shows multiple variously shaped, intraluminal plugs of loose connective tissue. The intervening alveolar walls show mild thickening by an inflammatory infiltrate, but the lung architecture is otherwise preserved, without features of established fibrosis. The high-magnification photomicrograph in Panel B (hematoxylin and eosin) shows an intraluminal fibromyxoid lesion with a cluster of inflammatory cells (asterisk), and regenerating epithelial cells, some with a flat shape that is consistent with type 1 pneumocytes, cover the surface of the bud (arrow). The high-magnification photomicrograph in Panel C (pentachrome stain) shows an intraluminal plug of loose connective tissue (green) that extends from one alveolus to the adjacent one through the pores of Kohn (butterfly pattern). Mild inflammation is present in the alveolar walls and surrounding parenchyma. The low-magnification photomicrograph in Panel D (hematoxylin and eosin) shows a focal organizing pneumonia lesion that was surgically resected. The low-magnification photomicrograph in Panel E (hematoxylin and eosin) shows cicatricial organizing pneumonia with densely hyalinized and fibrotic luminal plugs (asterisk) and metaplastic bone formation (arrow) associated with preservation of the underlying lung architecture. The high-magnification photomicrograph in Panel F (hematoxylin and eosin) shows acute fibrinous and organizing pneumonia characterized by intraalveolar fibrin in the form of balls (asterisk) and intraluminal fibromyxoid lesions of organizing pneumonia (arrow).

Acute Fibrinous and Organizing Pneumonia

- A rare alveolar filling disease, acute fibrinous organizing pneumonia, is characterized by a patchy distribution (Figure 3F)
- This variant can be idiopathic or associated with other processes, such as diffuse alveolar damage, hypersensitivity pneumonitis, infection, drug toxicity, eosinophilic pneumonia, and connective-tissue disease

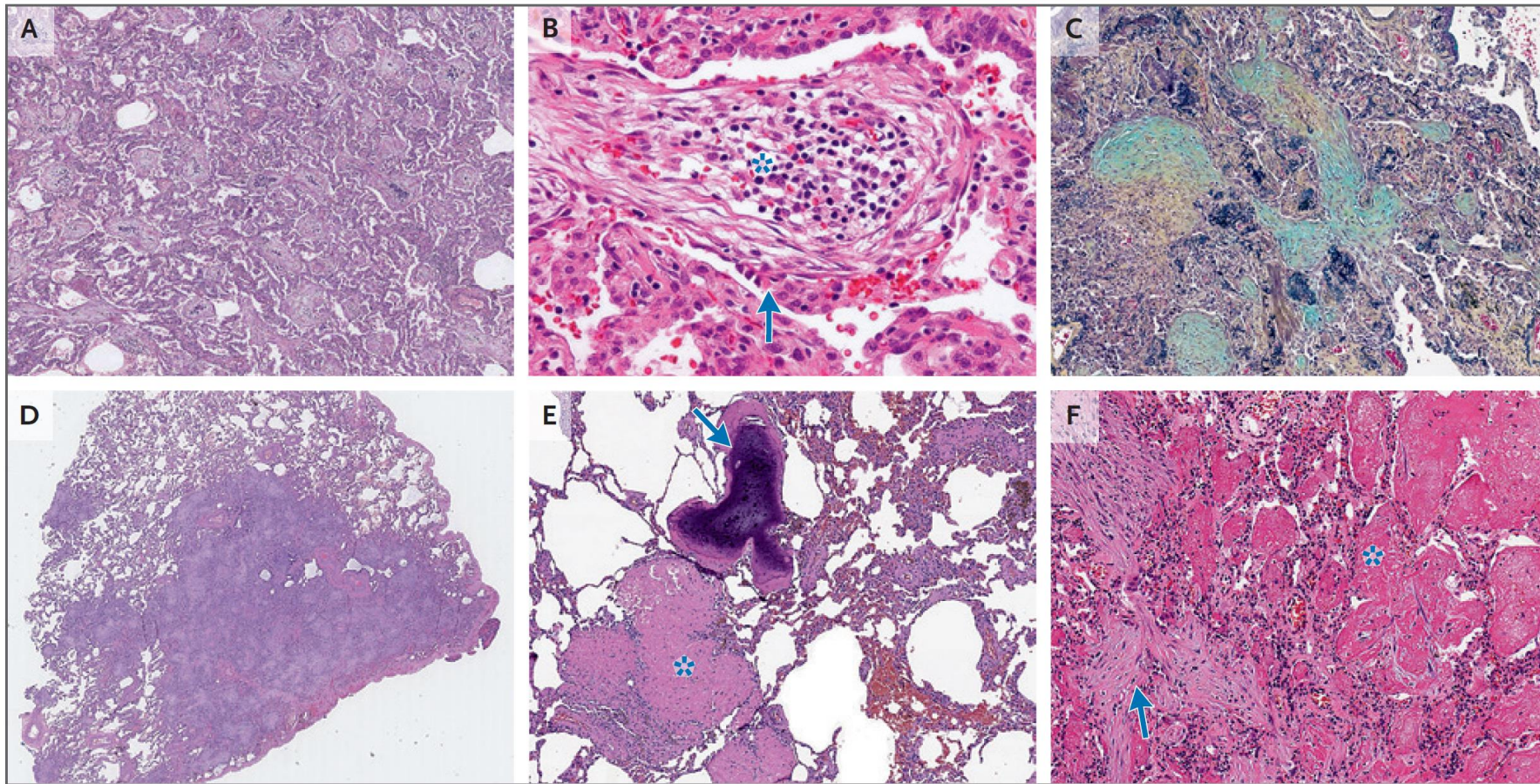

Figure 3. Histopathological Features of COP.

The low-magnification photomicrograph in Panel A (hematoxylin and eosin) shows multiple variously shaped, intraluminal plugs of loose connective tissue. The intervening alveolar walls show mild thickening by an inflammatory infiltrate, but the lung architecture is otherwise preserved, without features of established fibrosis. The high-magnification photomicrograph in Panel B (hematoxylin and eosin) shows an intraluminal fibromyxoid lesion with a cluster of inflammatory cells (asterisk), and regenerating epithelial cells, some with a flat shape that is consistent with type 1 pneumocytes, cover the surface of the bud (arrow). The high-magnification photomicrograph in Panel C (pentachrome stain) shows an intraluminal plug of loose connective tissue (green) that extends from one alveolus to the adjacent one through the pores of Kohn (butterfly pattern). Mild inflammation is present in the alveolar walls and surrounding parenchyma. The low-magnification photomicrograph in Panel D (hematoxylin and eosin) shows a focal organizing pneumonia lesion that was surgically resected. The low-magnification photomicrograph in Panel E (hematoxylin and eosin) shows cicatricial organizing pneumonia with densely hyalinized and fibrotic luminal plugs (asterisk) and metaplastic bone formation (arrow) associated with preservation of the underlying lung architecture. The high-magnification photomicrograph in Panel F (hematoxylin and eosin) shows acute fibrinous and organizing pneumonia characterized by intraalveolar fibrin in the form of balls (asterisk) and intraluminal fibromyxoid lesions of organizing pneumonia (arrow).

Differential Diagnosis

- The differential diagnosis of COP includes a broad spectrum of diseases that have similar clinical and radiologic features
- The most important mimic of COP is community-acquired pneumonia
- Often, it is the absence of a response to antibiotic treatment that suggests COP

Differential Diagnosis

- The following clinical processes associated with fluctuating, multifocal, parenchymal consolidation on radiologic studies should be considered:
- hypersensitivity pneumonitis (exposure to a known etiologic agent), eosinophilic pneumonia (elevated blood or alveolar eosinophil levels), alveolar hemorrhage (hemoptysis), and vasculitis (presence of antineutrophil cytoplasmic antibody)

Differential Diagnosis

- Pulmonary lymphoma and invasive mucinous adenocarcinoma may have a radiologic appearance similar to that of COP (patchy, nodular areas of consolidation with an air bronchogram)
- The concurrent or sequential presentation of organizing pneumonia and nonspecific interstitial pneumonia should trigger a search for an underlying cause (e.g., connective-tissue disease, antisyntetase syndrome, hypersensitivity pneumonitis, or drug toxicity).

TREATMENT

Treatment

- Treatment of COP is empirical because no prospective, randomized treatment trials have been performed
- A decision to initiate therapy and the choice of therapy depend on the severity of the clinical, physiological, and radiologic abnormalities at presentation and the rapidity of disease progression
- Spontaneous improvement has been reported (in <10% of patients), mainly in patients who have mild disease (few symptoms and a limited extent of disease) or contraindications or who have declined therapy

Glucocorticoid Therapy

- Systemic glucocorticoid therapy is the preferred treatment for symptomatic patients with respiratory impairment due to COPD
- The usual starting dose is 0.5 to 1 mg of prednisone per kilogram of body weight per day (on the basis of ideal body weight), up to a maximum of 60 mg per day, given as a single oral dose in the morning
- This initial dose is given for 2 to 4 weeks

Glucocorticoid Therapy

- Depending on the clinical response, the dose is tapered to 0.25 mg per kilogram per day to complete 4 to 6 months of therapy
- Over the next 6 to 12 months, the oral glucocorticoid dose is gradually tapered to zero if the patient's condition remains stable or improves.
- Glucocorticoid therapy usually induces clinical improvement, beginning within 24 to 72 hours

Glucocorticoid Therapy

- Patients usually have decreased symptoms, followed by resolution of the radiologic findings within 3 months after diagnosis
- *Pneumocystis jirovecii* prophylaxis is recommended with doses of prednisone higher than 20 mg per day
- For patients with severe or rapidly progressive disease and impending respiratory failure, high-dose glucocorticoid therapy with methylprednisolone (500 to 1000 mg administered intravenously each day for 3 to 5 days) may be required, with a transition to oral therapy once the patient's condition improves (typically within several days)

Glucocorticoid Therapy

- Relapse (i.e., worsening symptoms or the appearance of characteristic new opacities or the worsening of residual shadows on chest CT scans obtained during or after glucocorticoid treatment) has been reported in less than 25% of cases, usually within the first year after the initial presentation
- Relapses can occur when treatment is tapered or stopped too quickly

Glucocorticoid Therapy

- Most relapses occur when the prednisone dose is reduced to 15 mg per day or less. Several factors have been associated with relapse: delayed diagnosis;
 - delayed initiation of treatment (>2 months after the onset of symptoms);
 - severe disease, including multifocal opacities;
 - the presence of traction bronchiectasis on chest imaging;
 - abnormal diffusing capacity for carbon monoxide (<50% of the predicted value);
 - the presence of cholestasis
 - hypoxemia (partial pressure of arterial oxygen, <70 mm Hg); and histopathological findings of intraalveolar fibrin or scarring and remodeling of the background lung parenchyma

Glucocorticoid Therapy

- Relapses are commonly treated by resuming or increasing glucocorticoid treatment
- One study showed that treatment of relapse with lower doses of a glucocorticoid (≤ 20 mg per day) resulted in lower cumulative doses and lower rates of side effects than a higher dose, with a similar objective benefit
- Relapse has not been associated with increased morbidity or mortality among patients with COP

Other Therapies

- An alternative agent can be considered for patients in whom the initial therapy with systemic glucocorticoids does not result in clinical improvement or for those in whom glucocorticoids cannot be tapered to a safe level that is free of unacceptable adverse effects.

Macrolide Antibiotics

- Case reports and small, retrospective series have suggested that macrolide antibiotics with antiinflammatory properties (e.g., erythromycin or clarithromycin) might be a useful adjunct or alternative to oral glucocorticoid therapy in patients with COP
- Macrolide treatment is usually administered for 3 to 6 months or longer, with close monitoring during withdrawal of treatment to prevent relapse. Unfortunately, macrolides appear to be less effective than glucocorticoids.

Cytotoxic Therapy

- Azathioprine or cyclophosphamide is not recommended in patients with COP except in very rare cases in which other approaches have failed
- For patients with normal renal function, the initial dose of azathioprine is 1 to 2 mg per kilogram per day (given as a single oral daily dose), up to a maximum of 150 mg per day
- The recommendation is to start at a dose of 50 mg daily and slowly increase the dose over a period of 2 to 4 weeks, with treatment continued for at least 3 months
- Given the toxic effects associated with cyclophosphamide, therapy should be discontinued after 6 months

Mycophenolate Mofetil and Other Agents

- Mycophenolate mofetil, an inhibitor of proliferating lymphocytes, is increasingly used as a glucocorticoid-sparing agent in the treatment of fibrotic lung disease, including COP
- In case reports, cyclosporine, rituximab, and intravenous immune globulin have been used with limited success (usually in combination with glucocorticoids) to treat rapidly progressive disease or glucocorticoid-resistant organizing pneumonia.

Prognosis

- The prognosis and response to treatment for patients with COP are generally excellent
- Patients with radiologic airspace opacities have much better outcomes than those with reticular opacities
- For patients who are hospitalized, the length of stay is usually less than 3 weeks, and improvement is generally rapid (often within 72 hours and rarely >10 days) after diagnosis and initiation of glucocorticoid treatment

Prognosis

- Progressive respiratory failure requiring mechanical ventilation and resulting in death is rare in patients with organizing pneumonia
- In most retrospective studies, death from COP occurs in less than 10% of cases and the cause of death is most often unrelated to COP
- The 5-year survival rate exceeds 90%. However, the mortality rate among patients with COP is higher than that in the general population
- Death is more commonly reported among patients with secondary organizing pneumonia, usually as a result of the underlying illness.

Future Directions

- The incidence and prevalence of COP remain poorly defined
- Given the improved definition of the disorder, however, ongoing, prospective collection of data from idiopathic interstitial pneumonia registries should clarify this issue
- More studies are needed to distinguish primary COP from secondary organizing pneumonia

Future Directions

- ➡ The dose and duration of glucocorticoid therapy remain poorly defined, and the usefulness of immunosuppressive therapy as primary or secondary treatment is unknown
- ➡ Deciphering the cellular and molecular mechanisms underlying the development and resolution of organizing pneumonia may allow for greater progress in identifying risk factors and appropriate therapeutic strategies for the unrelentingly progressive and irreversible fibrotic lesion in UIP
- ➡ In particular, an understanding of the difference between fibroblastic foci and Masson's bodies may lead to identification of better diagnostic and therapeutic approaches to organizing pneumonia and UIP.